Severe Dental Infection

Dr. Bryan W McLelland, DDS

Tooth
#30

A: 23.6mm
A

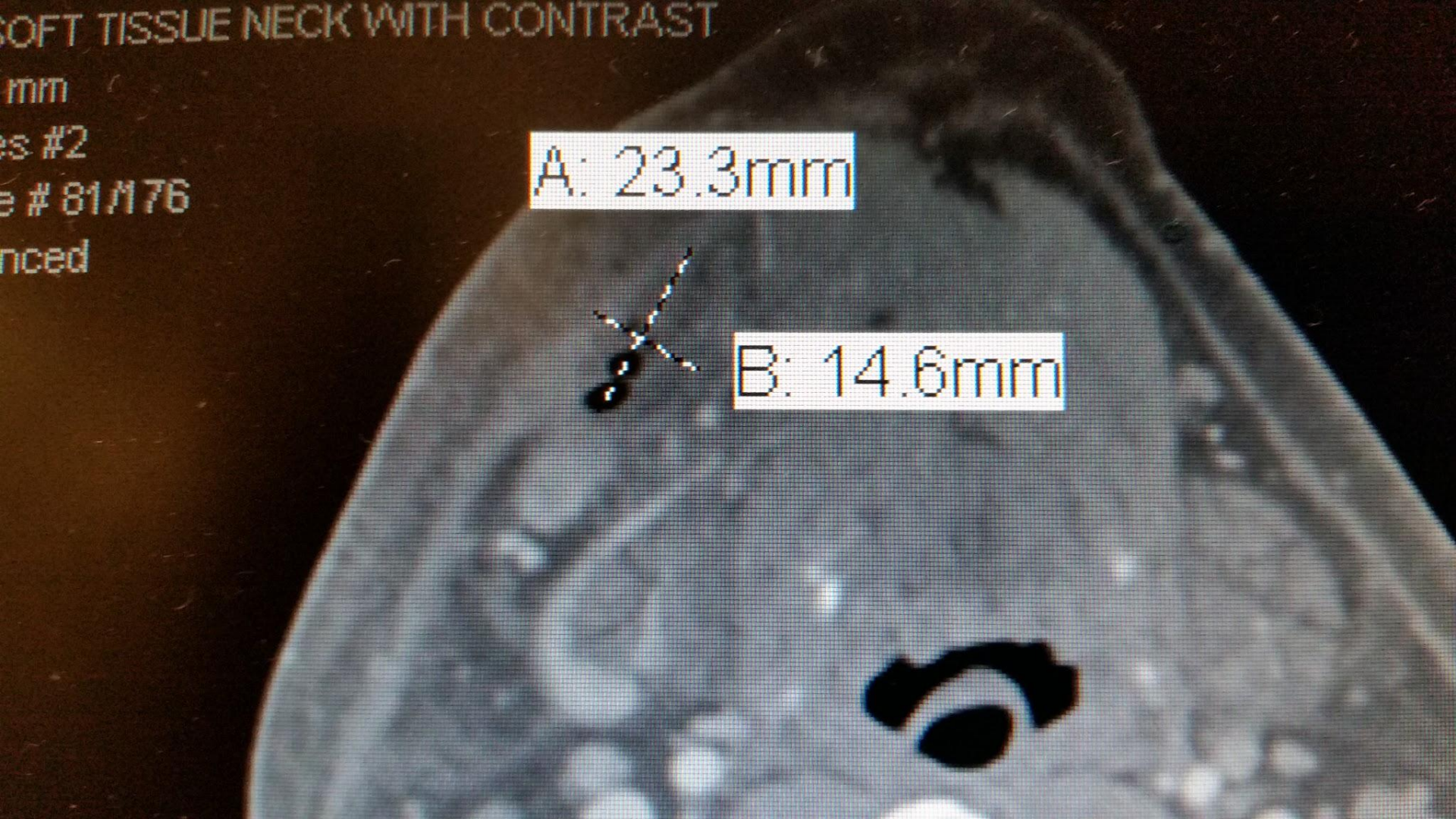
OFT TISSUE NECK WITH CONTRAST
mm
s #2
e # 81M76
nced
A: 23.3mm
B: 14.6mm

Chest Erythema

I marked the chest to watch for advancement of the erythema

Immediately after
the I and D

Dentist Brain Candy

Bryan McLelland, DDS

info@dentistbraincandy.com

Store.dentistbraincandy.com

Dentistbraincandy.teachable.com

www.dentistbraincandy.com

Like This content?

Post a five star rating and review at iTUNES today!