Facial Reconstruction

Car Accident Damage fixed with Facial Implant

Dr Bryan McLelland, DDS
www.dentistbraincandy.com

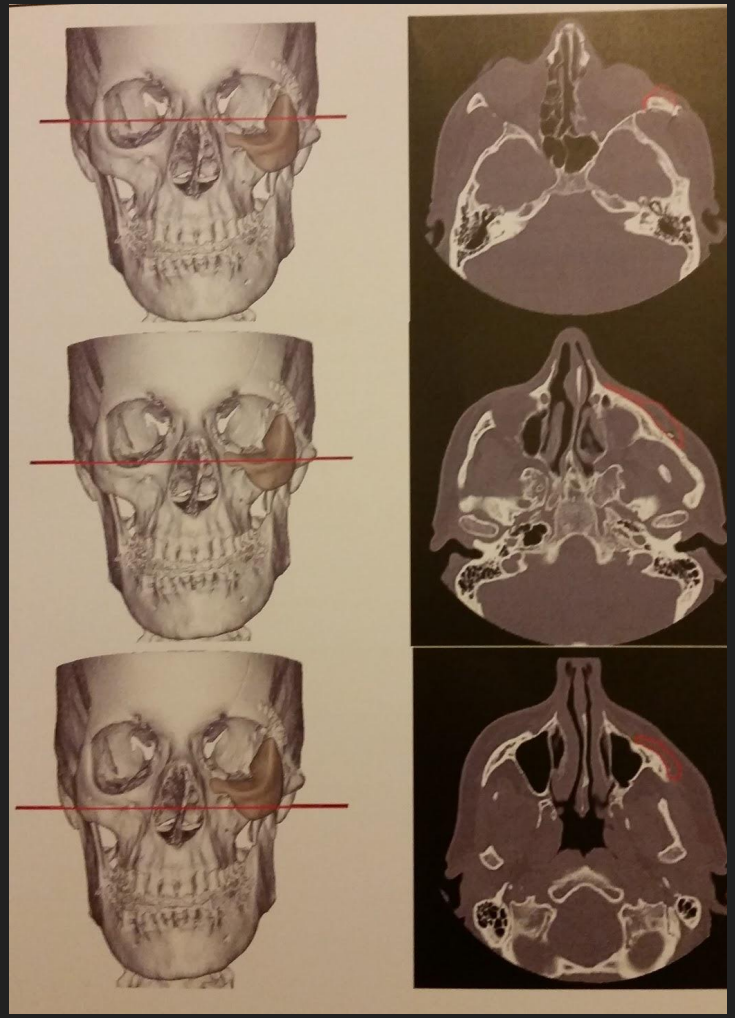

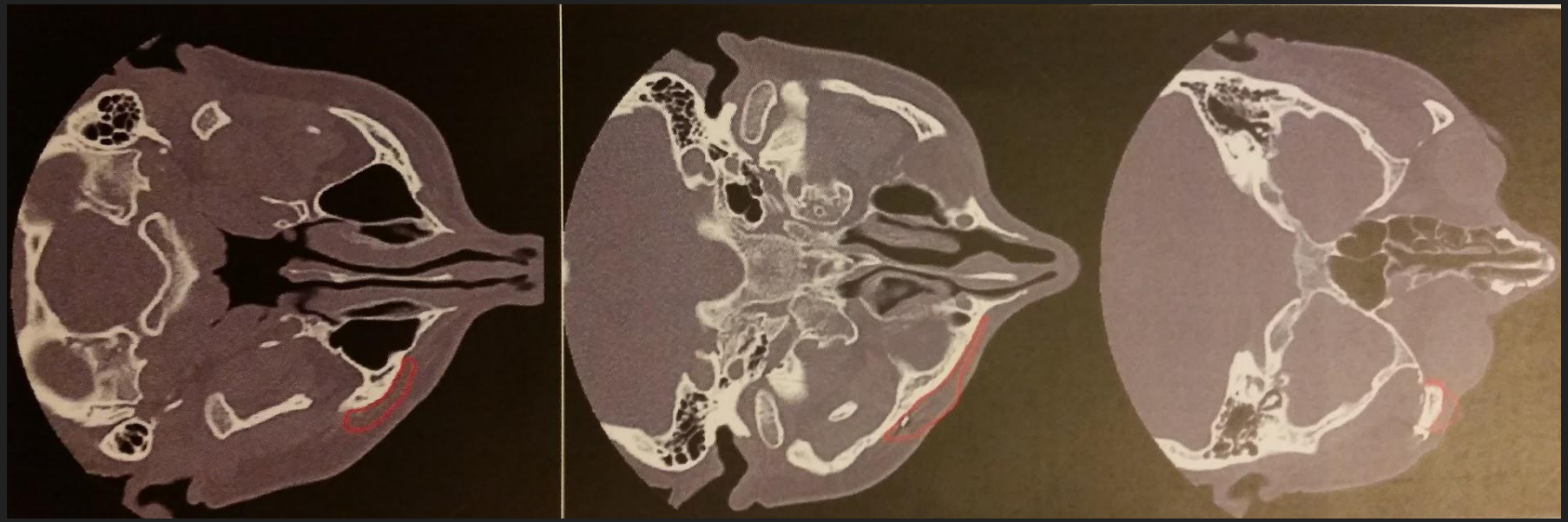

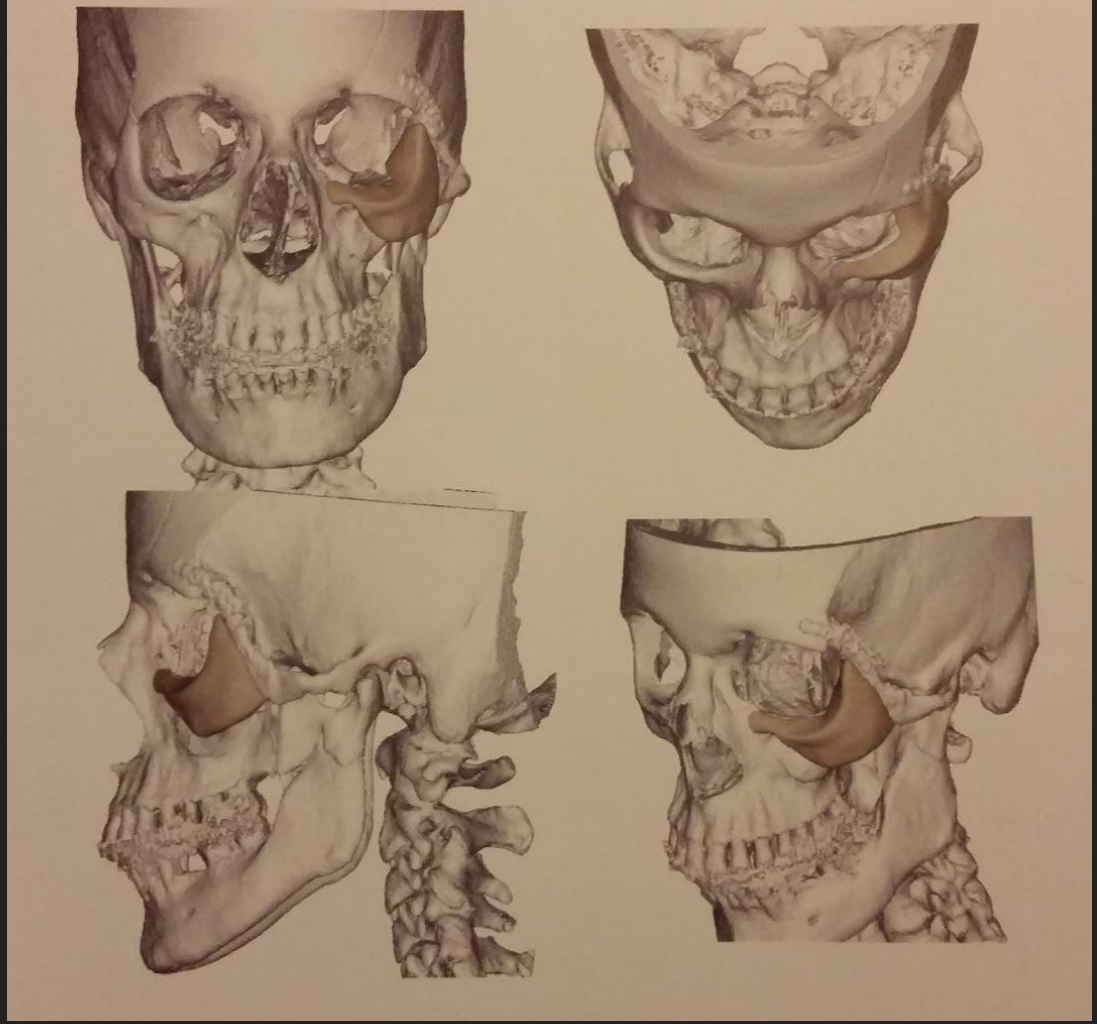

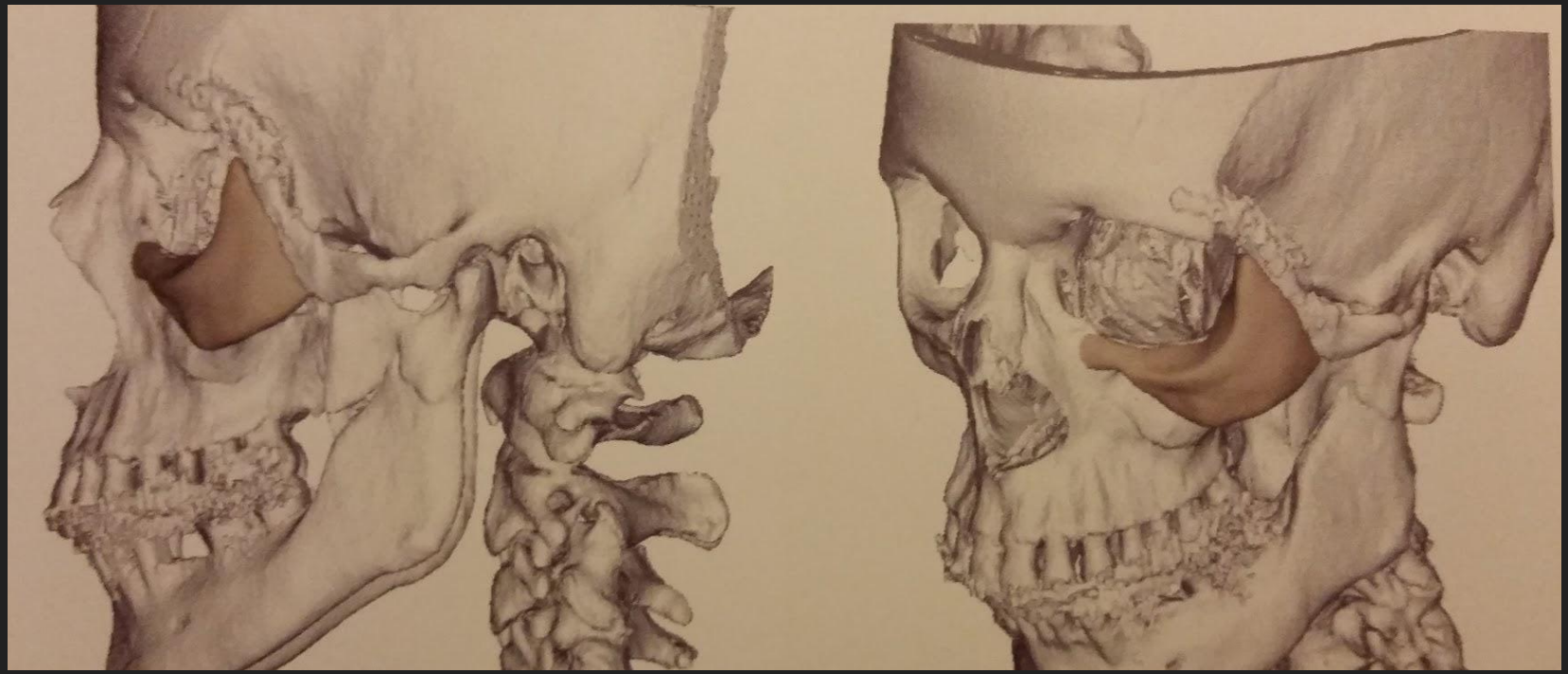

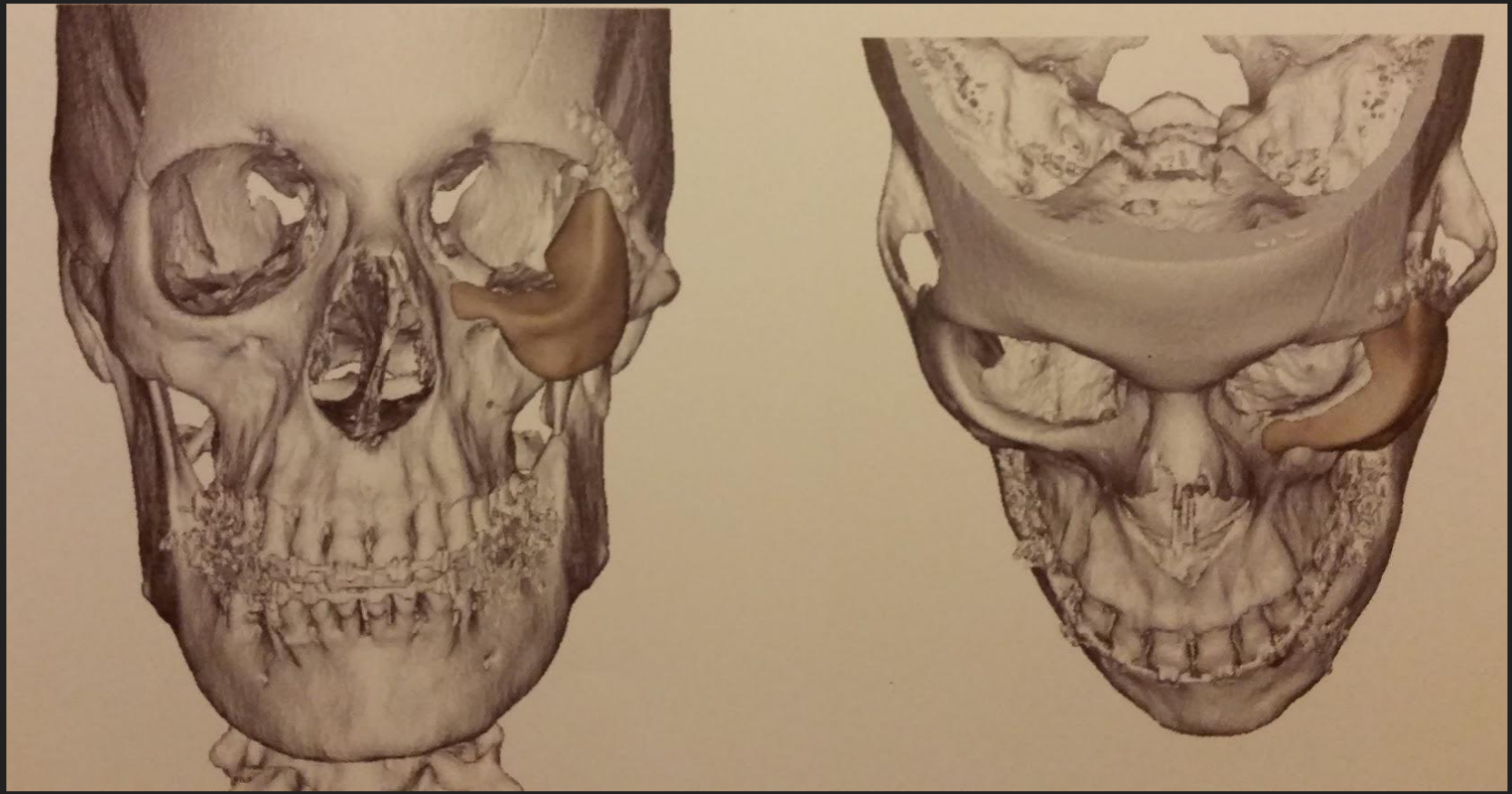

1512291002
Do Not Implant

Excellent pre surgery arch alignment

Galetti articulator

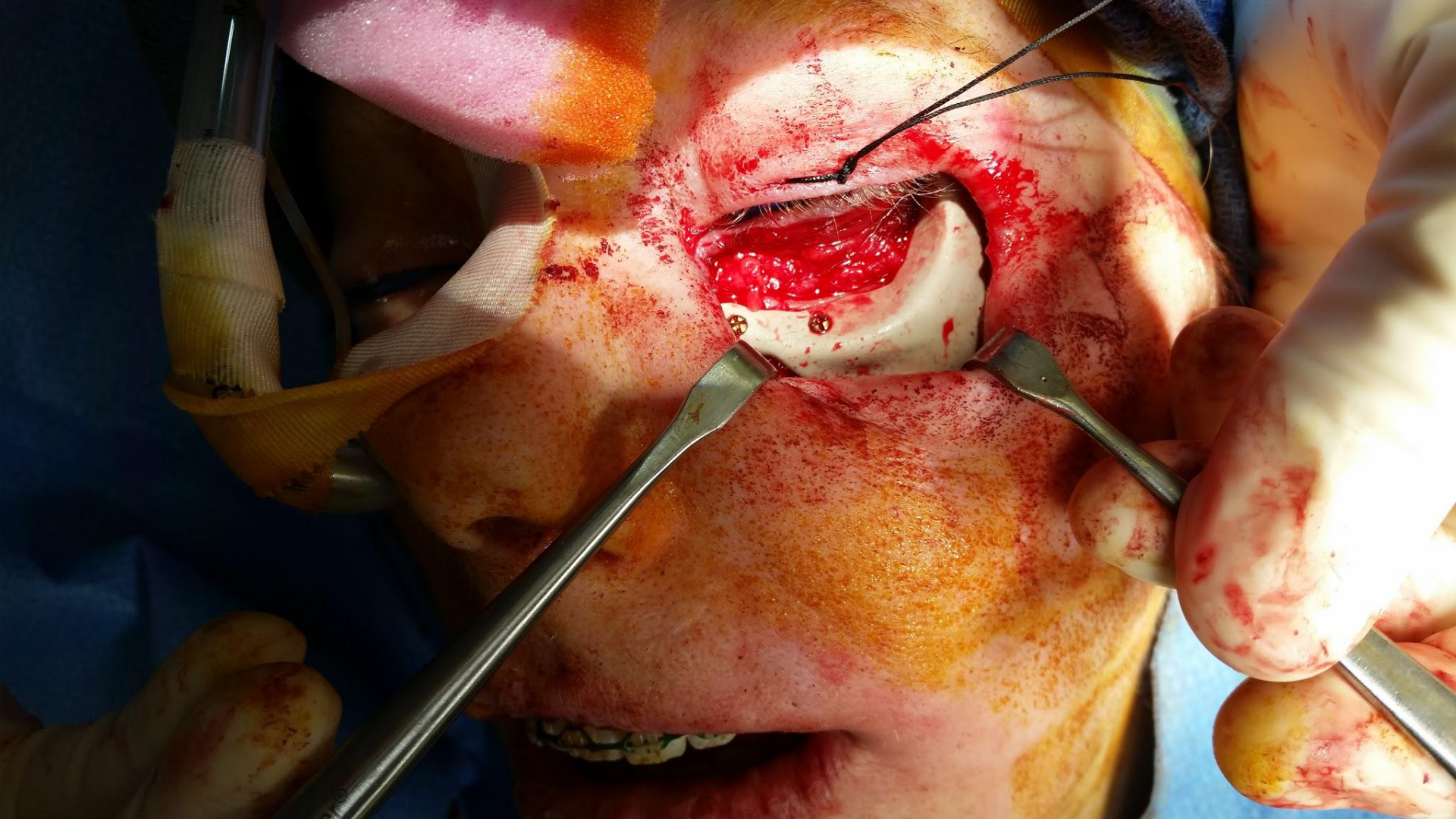

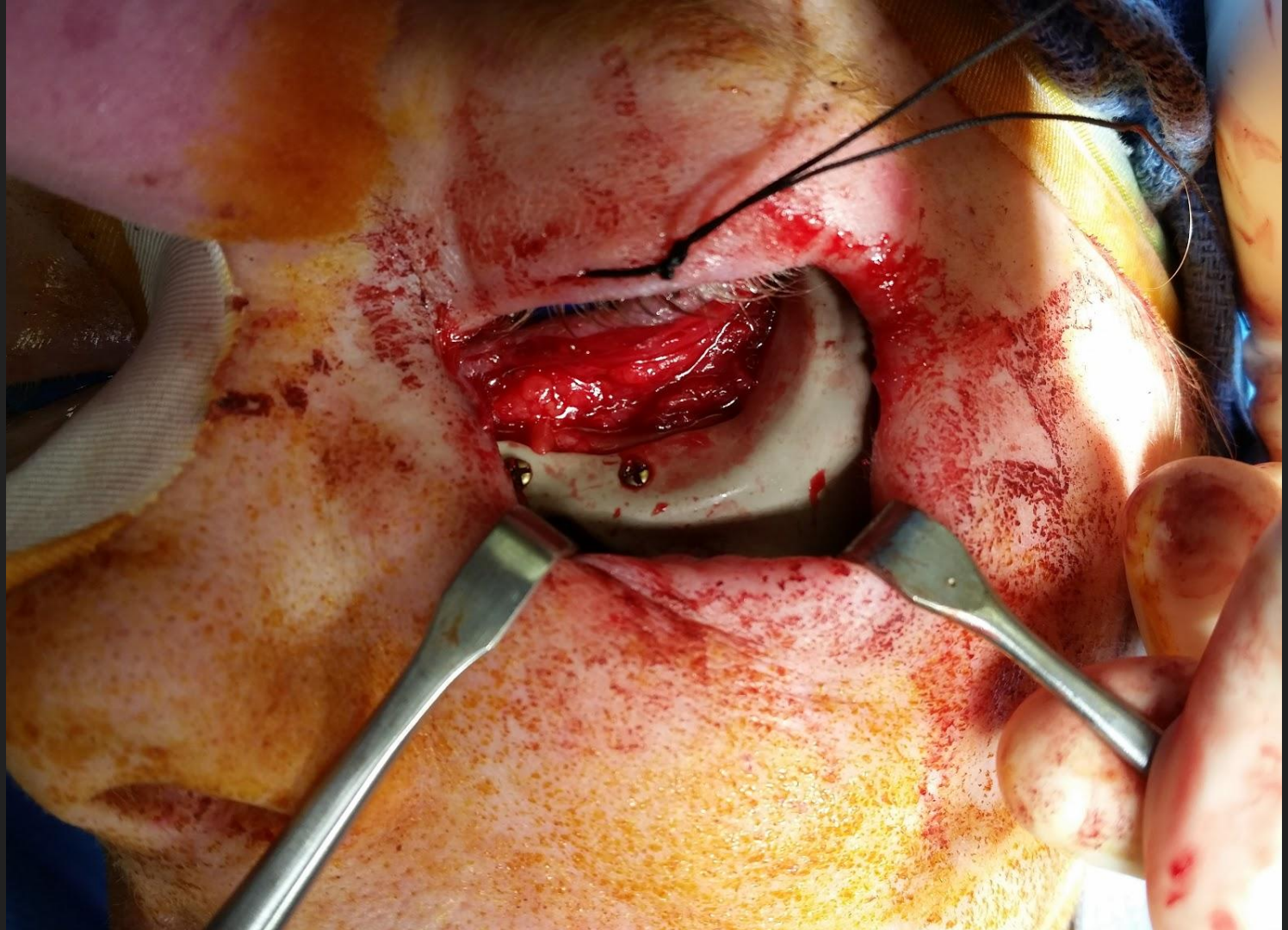

Superior view of orbital implant fixed in place and cheek implant fixed in place

Forced duction test was clear

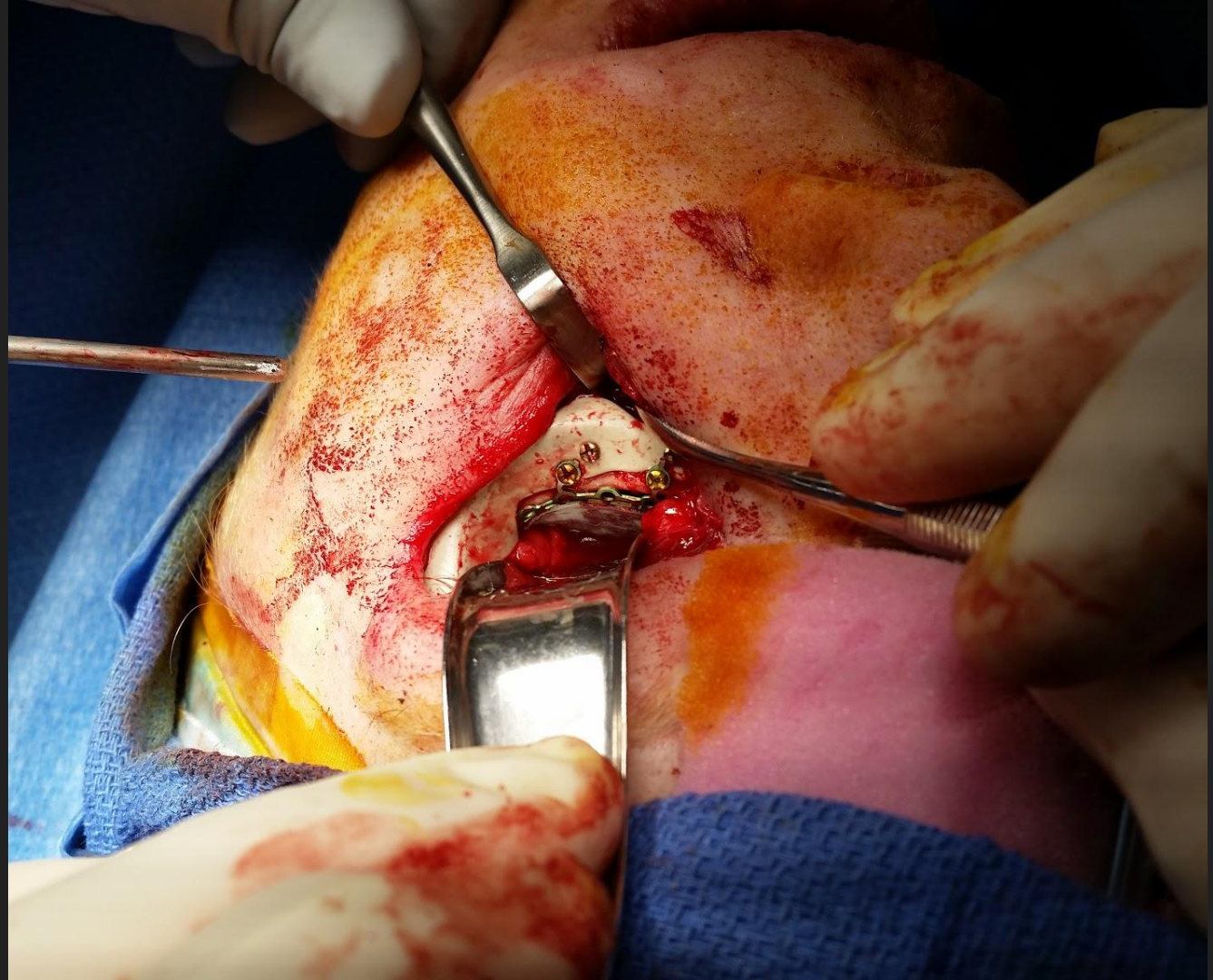

Intra oral view of the cheek/facial implant

Tunnel used to reduce the zygomatic arch prominence.

Dentist Brain Candy

www.dentistbraincandy.com